Original Article

Impact of Different Location of Incisions on Surgically Induced Astigmatism (SIA) after Phacoemulsification: A **Comparative Study**

Incisions on Surgically Induced Astigmatism (SIA) after Phacoemulsification

Attaullah Shah Bukhari¹, Suhail Ahmed Shah², Abdual Qadeem Soumro³, Mazhar Ali⁴, Ashiq Hussain⁵ and Muhammad Faaz Malik³

ABSTRACT

Objective: To evaluate the Impact of different locations of incisions on surgically induced astigmatism (SIA) after phacoemulsification.

Study Design: Longitudinal study

Place and Duration of Study: This study was conducted at the Khairpur Medical College and Teaching Hospital, Khairpur Mir's from July 2020 to December 2020.

Materials and Methods: A longitudinal study in which 100 patients with Keratometric Astigmatism of 1.5 D or less were included in the study after their consent. The participants were divided into two groups based on the type of incision, Group A received a Limbal incision, whereas, in Group B, a clear corneal incision was carried out. The pre and post-operative Keratometry K1 and K2 readings were recorded and tabulated on a data sheet. Data were analyzed using SPSS Version 21.0 and the paired t-test was applied to compare the mean K1 and K2 values of the different types of incisions at different sites (Superotemporal and Superonasal).

Results: Significant differences were seen in the K1 and K2 (P=0.002, P=0.039) Superotemporal readings in Group A. No significant difference was seen in the K1 and K2 (P=0.339, P=0.337) Superonasal readings in Group A. Significant difference was seen in the K1 and K2 (P≤0.001, P≤0.001) Superotemporal readings in Group B. Significant difference was seen in the K1 and K2 (P≤0.001, P≤0.001) Superonasal readings in Group B.

Conclusion: Both successfully showed less SIA post-operatively, however, Limbal incision induced less SIA after cataract surgery.

Key Words: Impact of Different Location, Surgically Induced Astigmatism (SIA), Phacoemulsification

Citation of article: Bukhari AS, Shah SA, Soumro AQ, Ali M, Hussain A, Malik MF. Impact of different location of incisions on surgically induced astigmatism (SIA) after phacoemulsification: A comparative study. Med Forum 2021;32(9):143-146.

INTRODUCTION

Pakistan is a third-world country in which most of the population is poor and lives in rural areas. Pakistan is another country filled with cataract patients and suffers from it the same way other countries do.

- ^{1.} Department of Ophthalmology, Khairpur Medical College Khairpur Mir's
- ^{2.} Department of Ophthalmology, Al-Ibrahim Eye Hospital, Isra Postgraduate Institute of Ophthalmology, Malir Karachi
- ^{3.} Department of Ophthalmology, Isra School of Optometry
- 4. Department of Ophthalmology, Syed Abdullah Shah Institute of Medical Science Sewhan Jamshoro,
- ^{5.} Muhammad Medical College Mirpur Khas

Correspondence: Dr. Attaullah Shah Bukhari, Associate Professor of Ophthalmology, Khairpur Medical College Khairpur Mir's

Contact No: 305-2011900

Email: drattaullahbukhari@yahoo.com

Received: April, 2021 Accepted: July, 2021 September, 2021 Printed:

Eye related issue is common worldwide, with 45 million people being blind with visual acuity of less than 3/60. Furthermore, half of the people residing in developing countries, similar to Pakistan are blind due to cataract¹. The leading cause of blindness in Pakistan is also due to cataracts²⁻³. Cataract related surgery is one of the most frequently occurring surgical procedures on the plant, with about 19 million per annum cataract patients having to undergo cataract surgery, with studies suggesting this number to go up to 30 million by 2020⁴. Phacoemulsification is now considered to be the gold standard in treating cataract, replacing manual extracapsular cataract surgery because it is simple, safe, quick, and produces lesser amount of corneal astigmatism⁵. Furthermore, it is associated with lesser complications than its predecessor extracapsular cataract surgery which can cause macular and corneal edema, rupturing of the capsule. and endophthalmitis⁶⁻⁷. Phacoemulsification is a procedure that has come into the knowledge of many patients and is more demanded by the patients due to its favorable outcomes, however, there are still some post-operative complications

associated with Phacoemulsification⁸⁻⁹. One of these is surgically induced astigmatism (SIA). To obtain the desired outcome, reduction in SIA and correcting any residual astigmatism is crucial in modern cataract surgery¹⁰⁻¹¹. The relation of SIA is linked to the type and location of the incisions made during surgery. These types of incisions include scleral, clear corneal, and posterior Limbal incisions, being carried out at different locations such as temporal, Superotemporal, Superonasal, and superior. Various studies have investigated SIA with regards to the type and location of incisions being carried out¹²⁻¹³. These types of studies are anecdotal in the country; therefore, a comparative study was conducted to evaluate the Impact of different locations of incisions on surgically induced astigmatism (SIA) after phacoemulsification

MATERIALS AND METHODS

After seeking the required approval from the institutional review board to carry out this study, a longitudinal interventional study was conducted at the Khairpur Medical College and Teaching Hospital from July 2020 to December 2020. In this study, there were 100 patients selected with equal gender distribution based on the convenience sampling technique. Patients with a keratometric astigmatism of 1.5D or less and who were enlisted for cataract surgery were included in this study. The patients were divided into two groups based on the type of incision to be performed. In Group A, a Limbal incision was to be carried out, whereas, in Group B, a clear corneal incision was to be performed. In both, groups, the site of incision was to be Superotemporal and Superonasal. Before the inclusion of the participants, they were informed thoroughly about their inclusion in the study, and they were only included in the study once written and verbal consent was acquired from them. Surgery was performed on all the patients by an experienced and well-qualified surgeon, with the Pre and Post-Operatively K1 and K2 readings being recorded. The procedure of giving the incision was carried out using topical anesthesia solution, in which Superotemporal incision was given in the right eye and Superonasal incision was given in the left eve. The size of the incision was 2.8mm Wound was eventually closed by corneal hydration without suture. Data were recorded and tabulated on a datasheet, analyzed using SPSS version 21, and the mean K values were compared using paired t-test with the level of significance being kept at $P \le 0.05$.

RESULTS

Figure 1: Shows the gender distribution in the two groups

Figure 2: Shows the pre and post-operative Superotemporal Keratometry

Figure 3: Shows the pre and post-operative Superonasal Keratometry

Table 1: Shows the comparison of Pre and Post-operative mean Keratometry values in Group A and B.

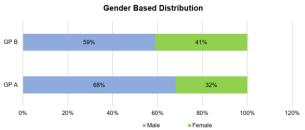

Figure No.1: Shows the gender distribution in the two groups

Superotemporal Keratometry

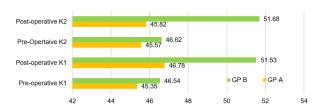

Figure No.2: Shows the pre and post-operative Superotemporal Keratometry

Pre-Operative K2

Pre-Operative K2

46.23
46.78

Post-operative K1

Pre-operative K1

45.63
45.82

42

44

46

48

50

52

54

Figure No.3: Shows the pre and post-operative Superonasal Keratometry

Table No.1: Shows the comparison of Pre and Postoperative mean Keratometry values in Group A and B

Pre and Post-Operative P-Value	
Compare the Mean Superotemporal K Readings of Group A	
K1	0.002
K2	0.039
Compare the Mean Superonasal K Readings of Group A	
K1	0.339
K2	0.337
Compare the Mean Superotemporal K Readings of Group B	
K1	≤0.001
K2	≤0.001
Compare the Mean Superonasal K Readings of Group B	
K1	≤0.001
K2	≤0.001

Paired t-test, p-value ≤0.05

DISCUSSION

SIA depends primarily on the size, type, and size of the incision, as well as the position and comfort of the surgeon that is performing this surgery¹³. There is scarcity in Pakistan on studies concerning which type and location of the incision are best suited to reduced SIA in patients, and since cataract is a highly concerning issue at hand in the region, more studies need to be conducted similar to ours. In our study, we conducted two different types of incisions, Limbal the clear corneal incision at and Superotemporal and Superonasal locations. Our study showed that both of the types of incisions produced a redundant SIA, however, Limbal incision induced less SIA than the clear corneal incision. Ernest et al, (2011) in his study showed similar results to our study when he compared surgically induced astigmatism between Limbal incisions and clear corneal at the time of cataract surgery. His study concluded that Limbal incision induced significantly less SIA relative to clear corneal incision¹⁴. This reduced induction of SIA is significant, as it will lead to a better visual and refractive outcome in patients. The literature also states that Limbal incisions offer a much faster healing rate and having greater resistance to deformation during pressure than those in the cornea¹⁵. Furthermore, clear corneal incisions also increase the susceptibility of endophthalmitis¹⁶. It can be concluded that in terms of surgical safety, Limbal incisions don't have any demerits. Reducing the width of the Limbal incision width can also have an impact on the amount of SIA, as shown by another study in which is the incision size was 2.2mm as compared to the 2.75mm group, there would be a lesser amount of SIA, corneal flattening and torque after one week (P: = .003, .006, and .014, respectively)¹⁷. Superotemporal and temporal incisions produce less SIA, this can be seen in our study and another study which stated that temporal incisions are associated with little SIA. Furthermore, it stated that if there are higher levels of preoperative astigmatism, superior incisions are more favorable and provided better outcomes when combine methods are not applied¹⁸. Our study shows that both Limbal and clear corneal are good methods of incisions, but surgeons should lean more towards Limbal incisions due to it producing little SIA. In the left eye, Superonasal incisions should be done, whereas in the right Superotemporal incisions should be carried out.

CONCLUSION

Both Limbal and clear corneal incision reduce SIA, however, a lesser amount of SIA is seen in Limbal incision.

Author's Contribution:

Concept & Design of Study: Attaullah Shah Bukhari Drafting: Suhail Ahmed Shah,

Abdual Qadeem Soumor Data Analysis: Mazhar Ali, Ashiq

Hussain, Muhammad

Faaz Malik

Revisiting Critically: Attaullah Shah Bukhari,

Suhail Ahmed Shah

Final Approval of version: Attaullah Shah Bukhari

Conflict of Interest: The study has no conflict of interest to declare by any author.

REFERENCES

- Ali MA, Zafar MU, Darashani S, Khan NS, Ahmed I, Sultan Z. Evaluation of visual outcome of 500 cases of cataract surgery using phacoemulsification technique in Pakistan Eye camp. Pak J Surg 2021;37(1):53-5.
- 2. Ali A, Tabassum Ahmed TA. Phacoemulsification: complications in first 300 cases. Pak J Ophthalmol 2007;23(2).
- 3. Ali A, Ahmed T, Ahmed T. Corneal problems during and after phacoemulsification by beginner phacoemulsification surgeon. Pak J Med Sci 2007; 23(3):401.
- 4. Uy HS, Edwards K, Curtis N. Femtosecond phacoemulsification: the business and the medicine. Current Opinion Ophthalmol 2012; 23(1):33-9.
- 5. Ye Z, He SZ, Li ZH. Efficacy comparison between manual small incision cataract surgery and phacoemulsification in cataract patients: a meta-analysis. Int J Clin Exp Med 2015;8(6):8848.
- 6. Yonekawa Y, Kim IK. Pseudophakic cystoid macular edema. Current Opinion Ophthalmol 2012;23(1):26-32.
- Lundström M, Behndig A, Montan P, Artzén D, Jakobsson G, Johansson B, et al. Capsule complication during cataract surgery: background, study design, and required additional care: Swedish Capsule Rupture Study Group report 1. J Cataract Refractive Surg 2009;35(10):1679-87.
- 8. Wang J, Su F, Wang Y, Chen Y, Chen Q, Li F. Intra and post-operative complications observed with femtosecond laser-assisted cataract surgery versus conventional phacoemulsification surgery: a systematic review and meta-analysis. BMC Ophthalmol 2019;19(1):1-8.
- 9. Klein HE, Krohne SG, Moore GE, Stiles J. Postoperative complications and visual outcomes of phacoemulsification in 103 dogs (179 eyes): 2006–2008. Veterinary Ophthalmol 2011; 14(2):114-20.
- Rainer G, Menapace R, Vass C, Annen D, Findl O, Schmetterer K. Corneal shape changes after temporal and superolateral 3.0 mm clear corneal incisions. J Cataract Refractive Surg 1999; 25(8):1121-6.

- 11. Barequet IS, Yu E, Vitale S, Cassard S, Azar DT, Stark WJ. Astigmatism outcomes of horizontal temporal versus nasal clear corneal incision cataract surgery. J Cataract Refractive Surg 2004; 30(2):418-23.
- 12. Lyhne N, Krogsager J, Corydon L, Kjeldgaard M. One year follow-up of astigmatism after 4.0 mm temporal clear corneal and superior scleral incisions. J Cataract Refractive Surg 2000; 26(1):83-7.
- 13. Habib A, Khan MS, Ishaq M. Effect of using version image guided system on surgically induced astigmatism (sia) in patients undergoing cataract surgery. PAFMJ 2018;68(6):1533-37.
- 14. Ernest P, Hill W, Potvin R. Minimizing surgically induced astigmatism at the time of cataract surgery using a square posterior limbal incision. J Ophthalmol 2011;2011.

- 15. Ernest P, Tipperman R, Eagle R, Kardasis C, Lavery K, Sensoli A, et al. Is there a difference in incision healing based on location? J Cataract Refractive Surg 1998;24(4):482-6.
- 16. ESCRS Endophthalmitis Study Group. Prophylaxis of postoperative endophthalmitis following cataract surgery: results of the ESCRS multicenter study and identification of risk factors. J Cataract Refractive Surg 2007;33(6):978-88.
- 17. Chang SW, Su TY, Chen YL. Influence of ocular features and incision width on surgically induced astigmatism after cataract surgery. J Refractive Surg 2015;31(2):82-8.
- 18. Hashemi H, Khabazkhoob M, Soroush S, Shariati R, Miraftab M, Yekta A. The location of incision in cataract surgery and its impact on induced astigmatism. Current Opinion Ophthalmol 2016; 27(1):58-64.